

Dental History

- *Most recent dental exam:*
1-Aug-1994
- *Most recent dental treatment:*
16-Feb-1994
- *Most recent dental X-Ray:*
31-Jan-1994
- *Teeth are cleaned:*
6 mo.
- *Significant event:*
Check-up



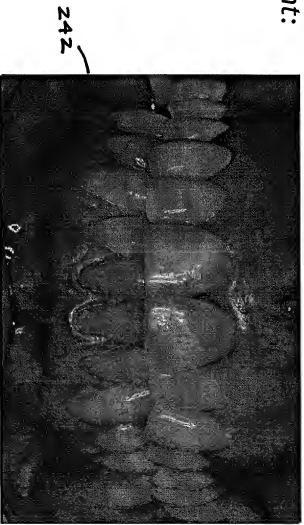

Retracted MIP

Fig. 14

Diagnostic Opinion: PERIODONTAL

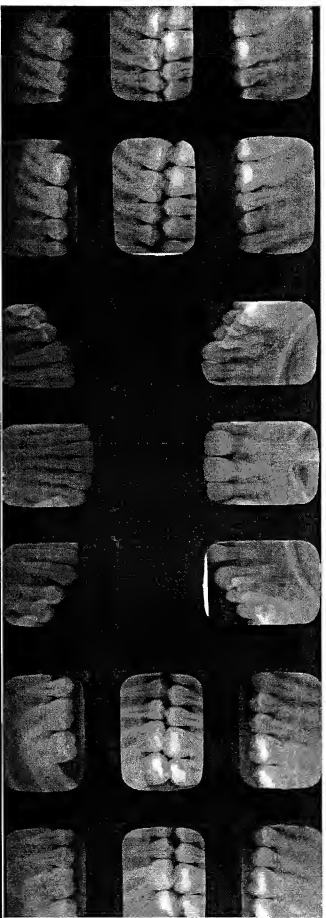

244

Full-Mouth Radiographs

Fig. 15

Diagnostic Opinion: PERIODONTAL



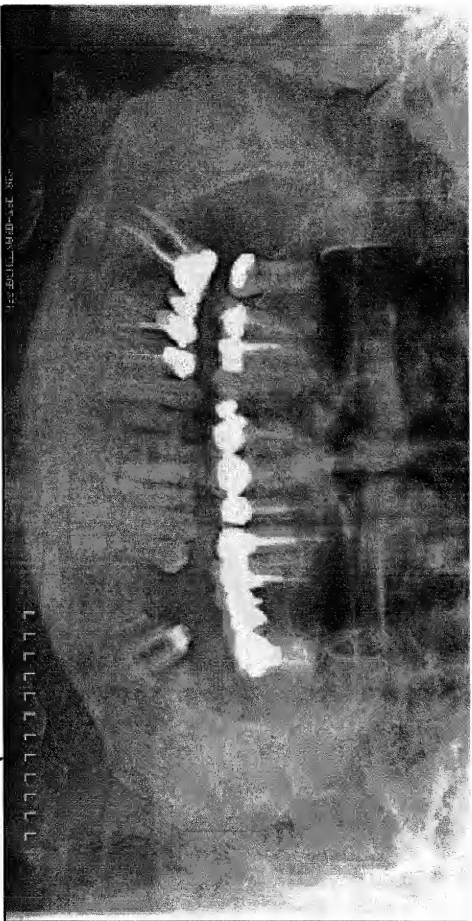

Panoramic Radiograph

Fig. 16

Diagnostic Opinion: PERIODONTAL

☐ Gingivitis (AAP1)

☒ Mild (AAPII)

☐ Moderate (AAPIII)

☐ Severe (AAPIV)

Modified by:

Attachment Loss / Chronic Periodontitis (bone loss):

☐ Site Specific Bone Loss:

☒ Horizontal Bone Loss: 2-15, 18-31

☐ Aggressive Periodontitis:

☐ Secondary Occlusal Traumatism:

— zsz

☐ Apical Root Resorption:

☐ Abrasion:

☐ Recession:

Fig. 17

Diagnostic Opinion: PERIODONTAL

RISK ASSESSMENT:

254



Low



Moderate



High

Generalized Prognosis:



Good



Fair



Poor



Hopeless

Specific Prognosis:



Good: 2-15, 18-31



Fair:



Poor:



Hopeless:

Fig. 18

Risk Assessment for Jane Doe

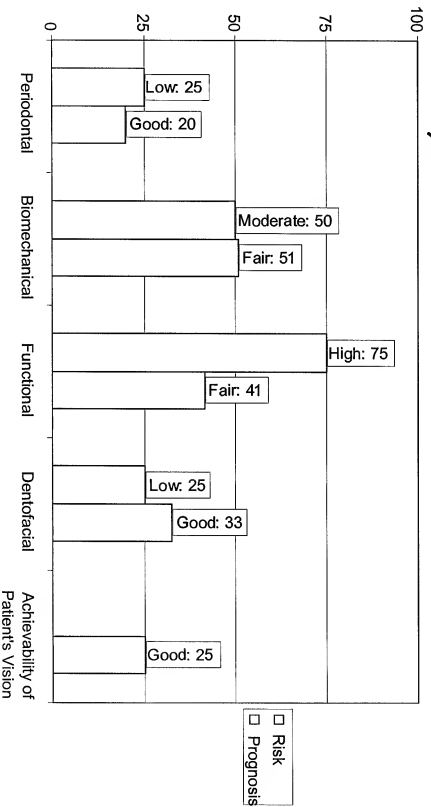

Fig. 19